



A.S.L. VC

Azienda Sanitaria Locale
di Vercelli

Corso M. Abbiate, 21 – 13100 VERCELLI

Tel. 0161 593111

www.aslvc.piemonte.it

posta certificata: aslvercelli@pec.aslvc.piemonte.it

P.I. / Cod. Fisc. 01811110020

**CONCORSO PUBBLICO, PER TITOLI ED ESAMI,
PER L'ASSUNZIONE A TEMPO INDETERMINATO DI N. 1
DIRIGENTE MEDICO – ORTOPEDIA E TRAUMATOLOGIA DI VERCELLI**

PROVA SCRITTA 1

Fratture del pilone tibiale


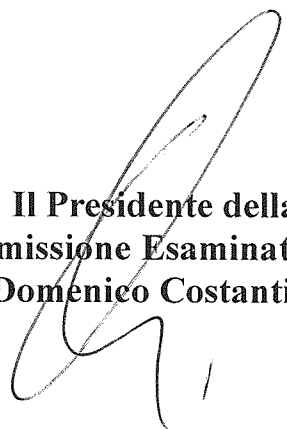

**Il Presidente della
Commissione Esaminatrice
Dott. Domenico Costantino ALOJ**

Vercelli, 06.02.2026



A.S.L. VC

Azienda Sanitaria Locale
di Vercelli

Corso M. Abbiate, 21 – 13100 VERCELLI

Tel. 0161 593111

www.aslvc.piemonte.it

posta certificata: aslvercelli@pec.aslvc.piemonte.it

P.I. / Cod. Fisc. 01811110020

**CONCORSO PUBBLICO, PER TITOLI ED ESAMI,
PER L'ASSUNZIONE A TEMPO INDETERMINATO DI N. 1
DIRIGENTE MEDICO – ORTOPEDIA E TRAUMATOLOGIA DI VERCELLI**

PROVA SCRITTA 2

Fratture esposte di gamba

PROVA NON

ESTRATTA

**Il Presidente della
Commissione Esaminatrice
Dott. Domenico Costantino ALOJ**

Vercelli, 06.02.2026



A.S.L. VC

Azienda Sanitaria Locale
di Vercelli

Corso M. Abbiate, 21 – 13100 VERCELLI

Tel. 0161 593111

www.aslvc.piemonte.it

posta certificata: aslvercelli@pec.aslvc.piemonte.it

P.I. / Cod. Fisc. 01811110020

**CONCORSO PUBBLICO, PER TITOLI ED ESAMI,
PER L'ASSUNZIONE A TEMPO INDETERMINATO DI N. 1
DIRIGENTE MEDICO – ORTOPEDIA E TRAUMATOLOGIA DI VERCELLI**

PROVA SCRITTA 3

Fratture periprotetiche di anca

PROVA NON

ESCRITTA

**Il Presidente della
Commissione Esaminatrice
Dott. Domenico Costantino ALOJ**

Vercelli, 06.02.2026

- M.S. 15 anni, maschio
- Caduto da cavallo

PROVA N. 1

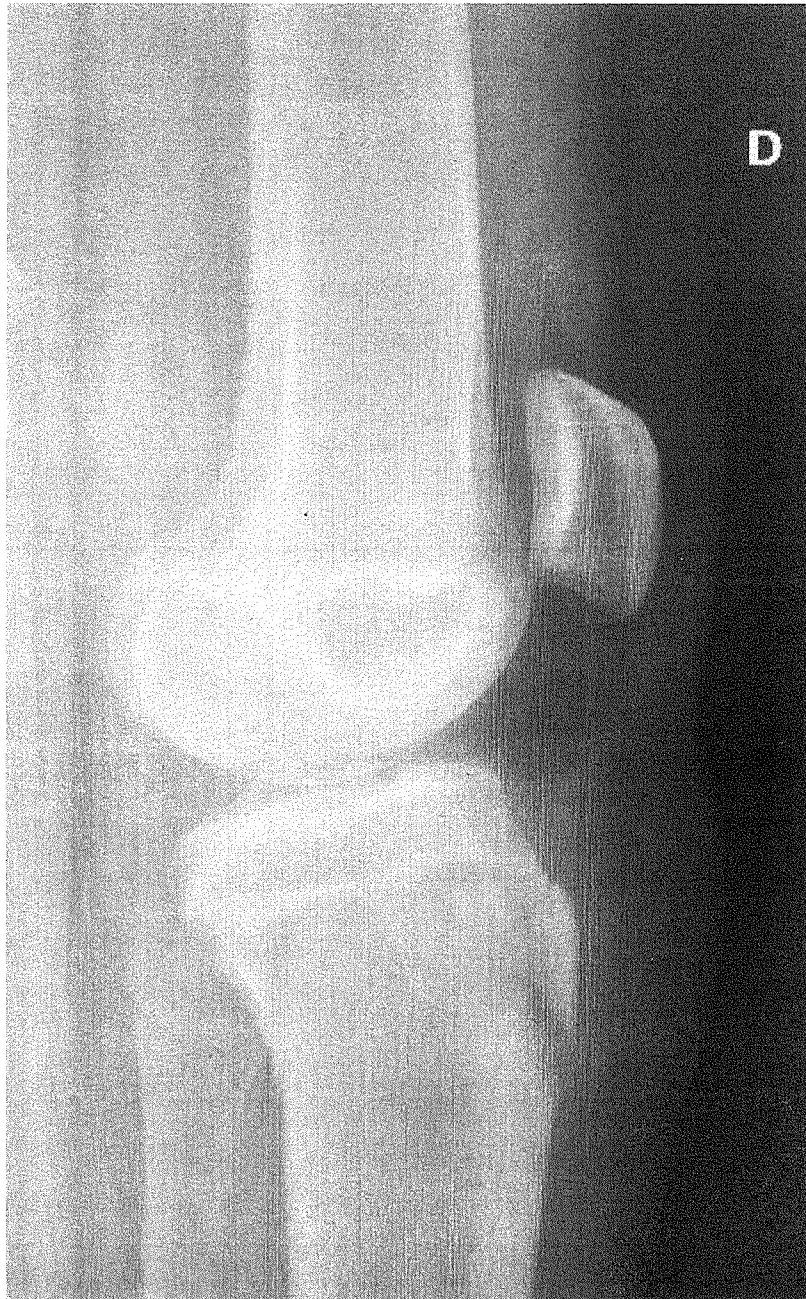

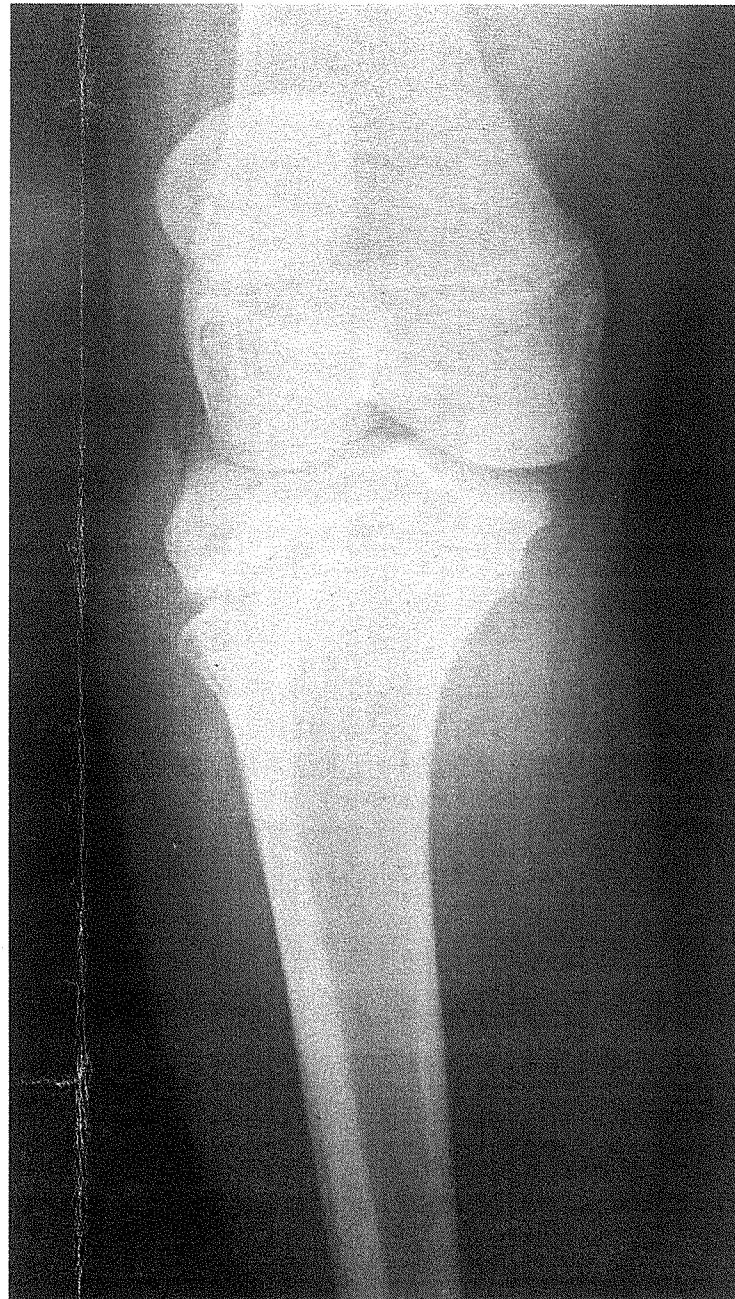

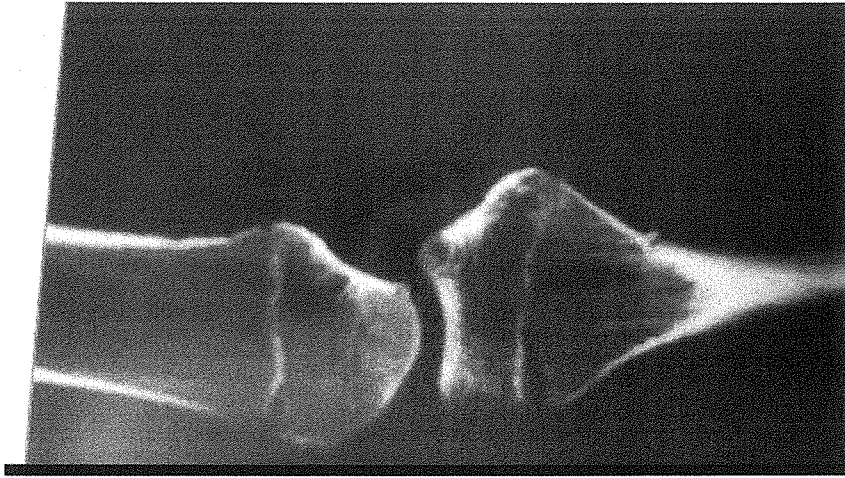

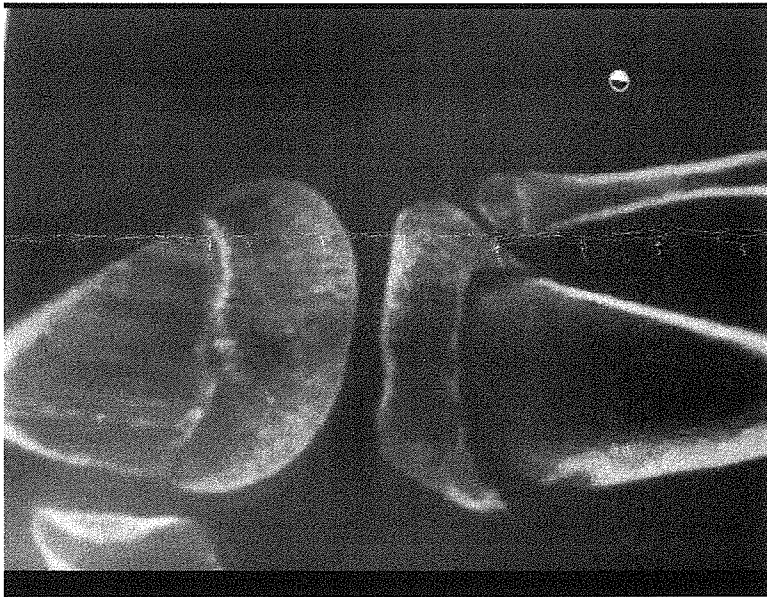

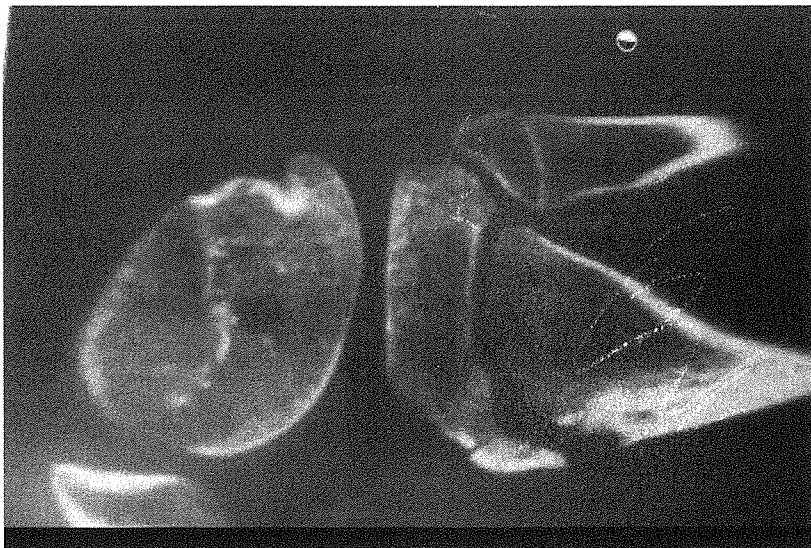

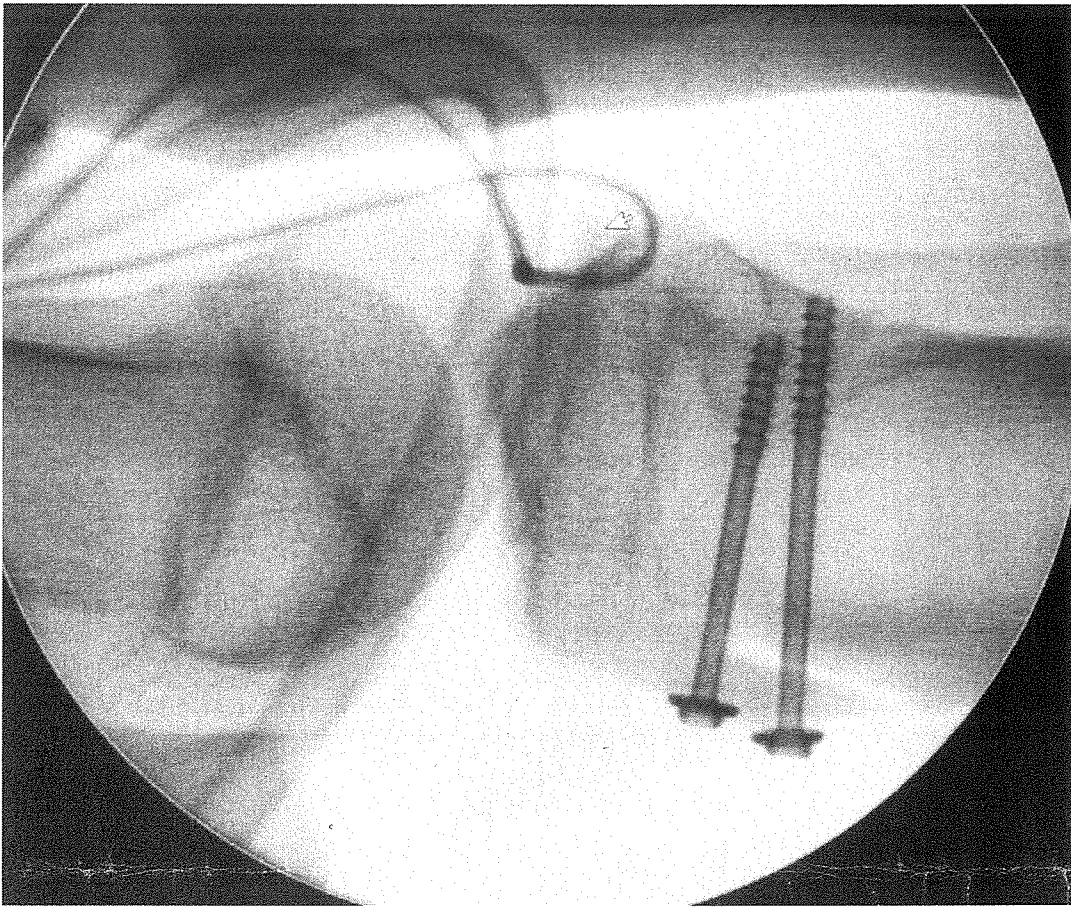

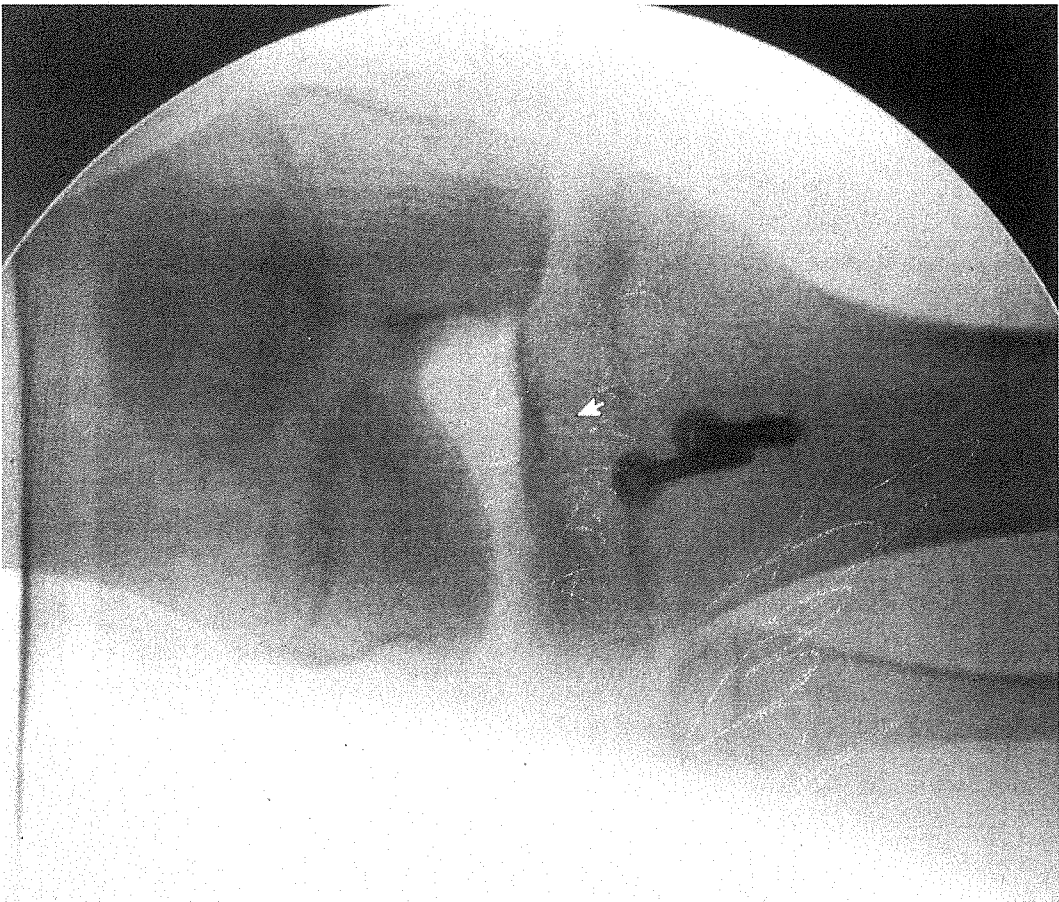

PROVA N. 2

B.R. 75 anni
Infezione da
Pseudomonas con
esposizione placca
tibiale e pseudartrosi

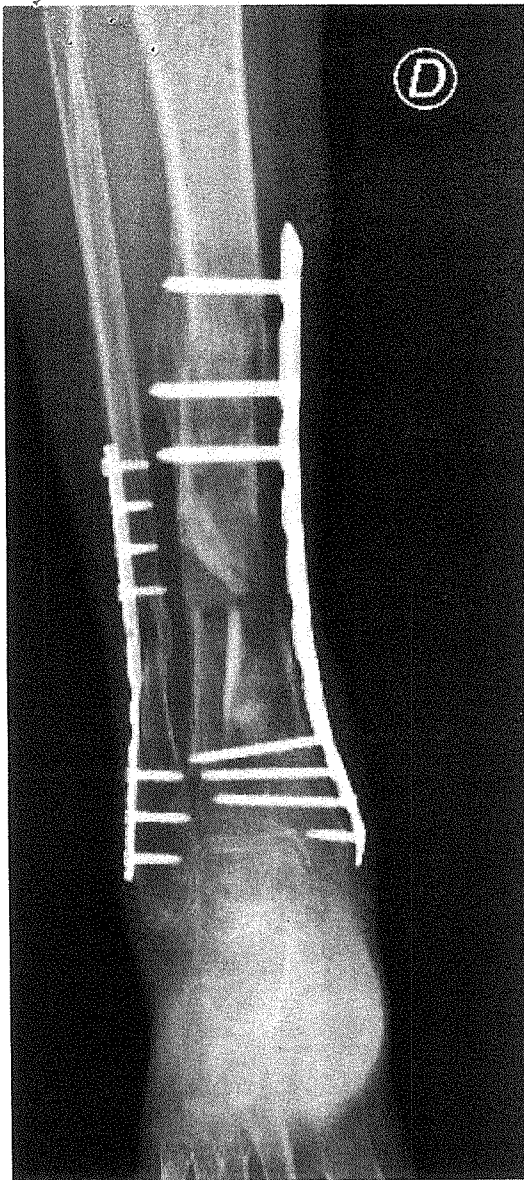

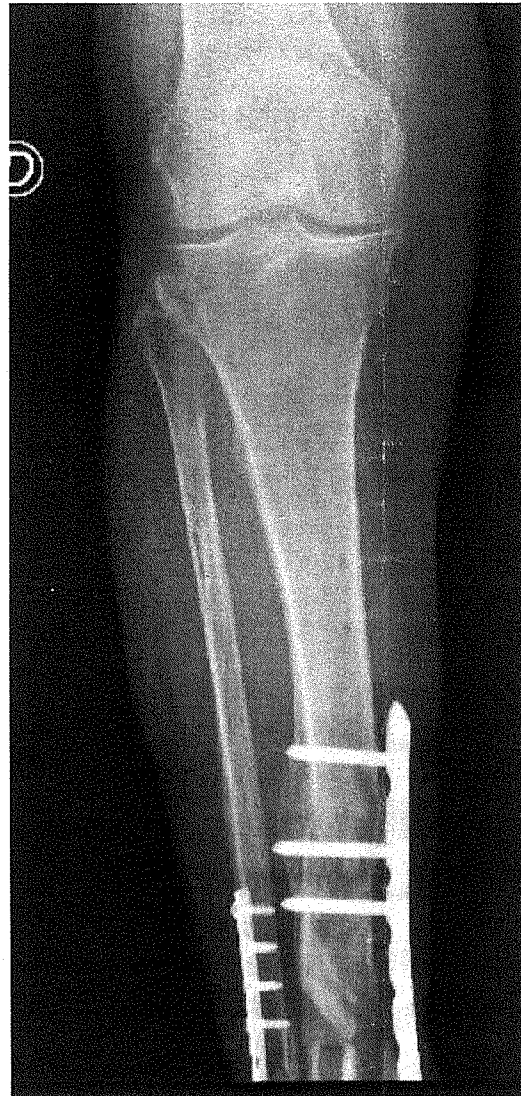

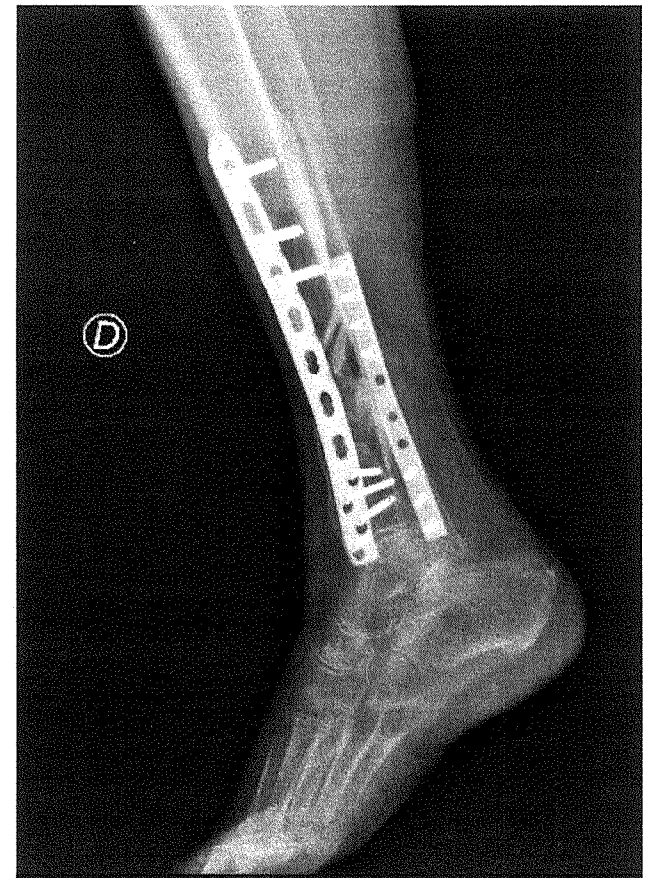

PROVA NON
ESTRATTA

[Handwritten signature]







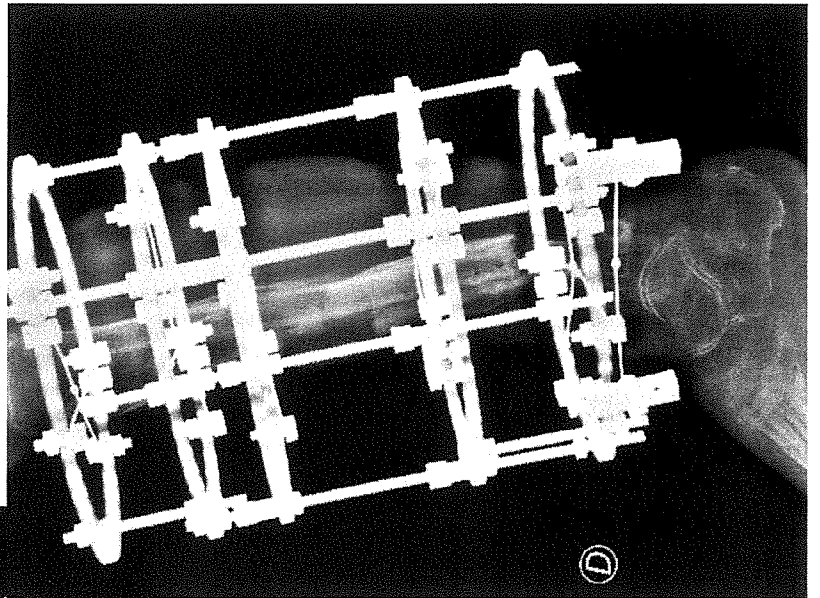

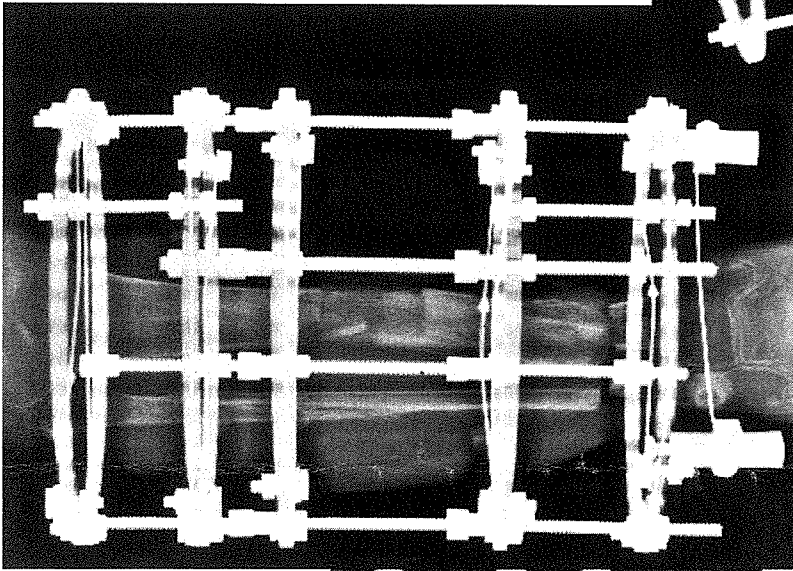

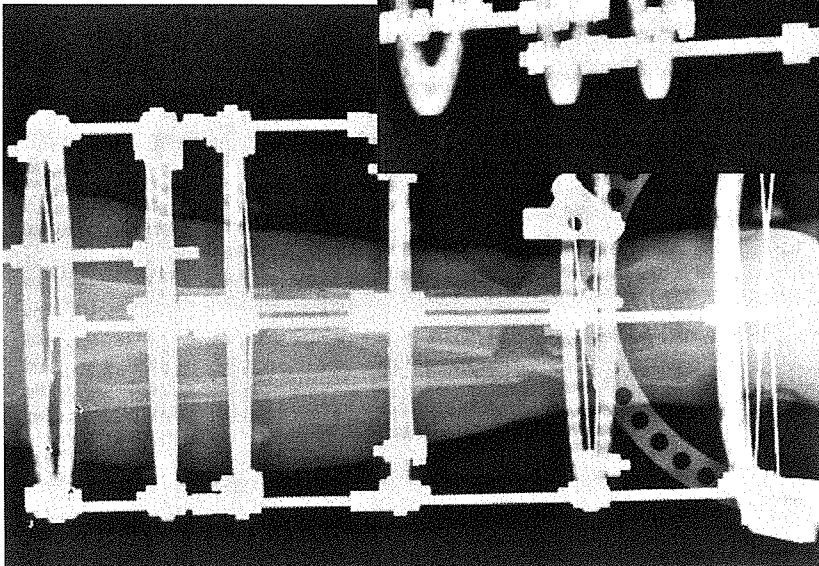

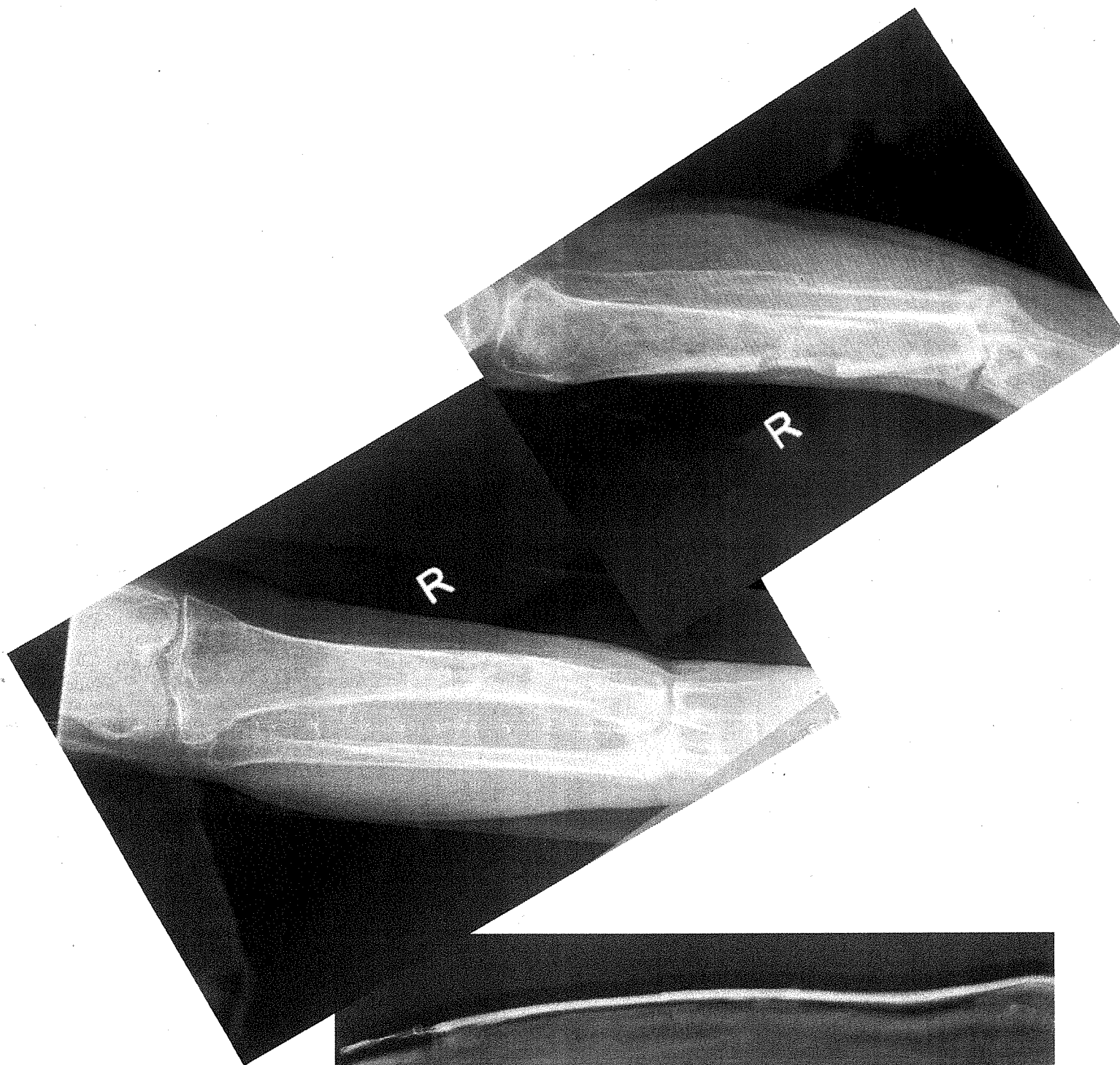

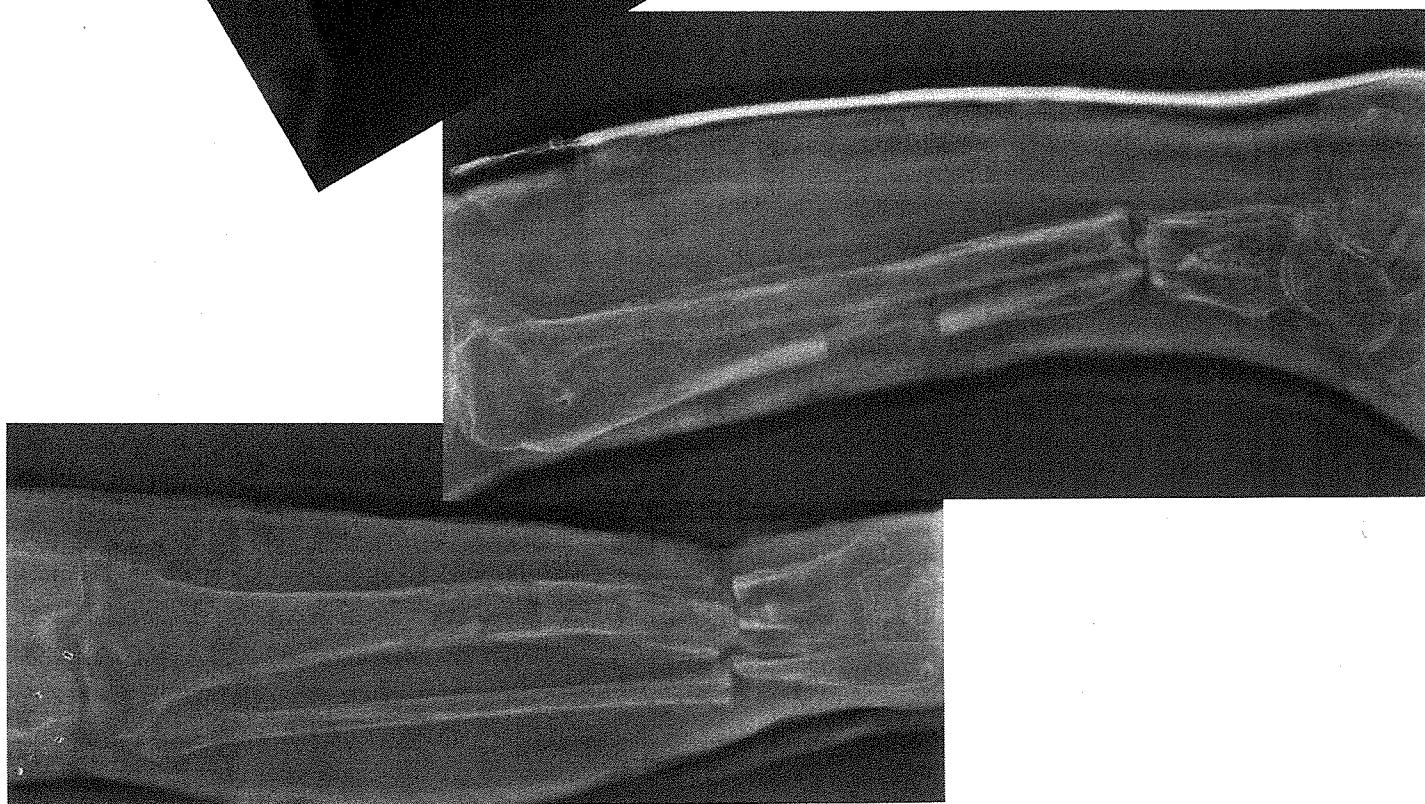

P.U. 69 anni, maschio,
Ptg da 1 aa

PROVA N.3

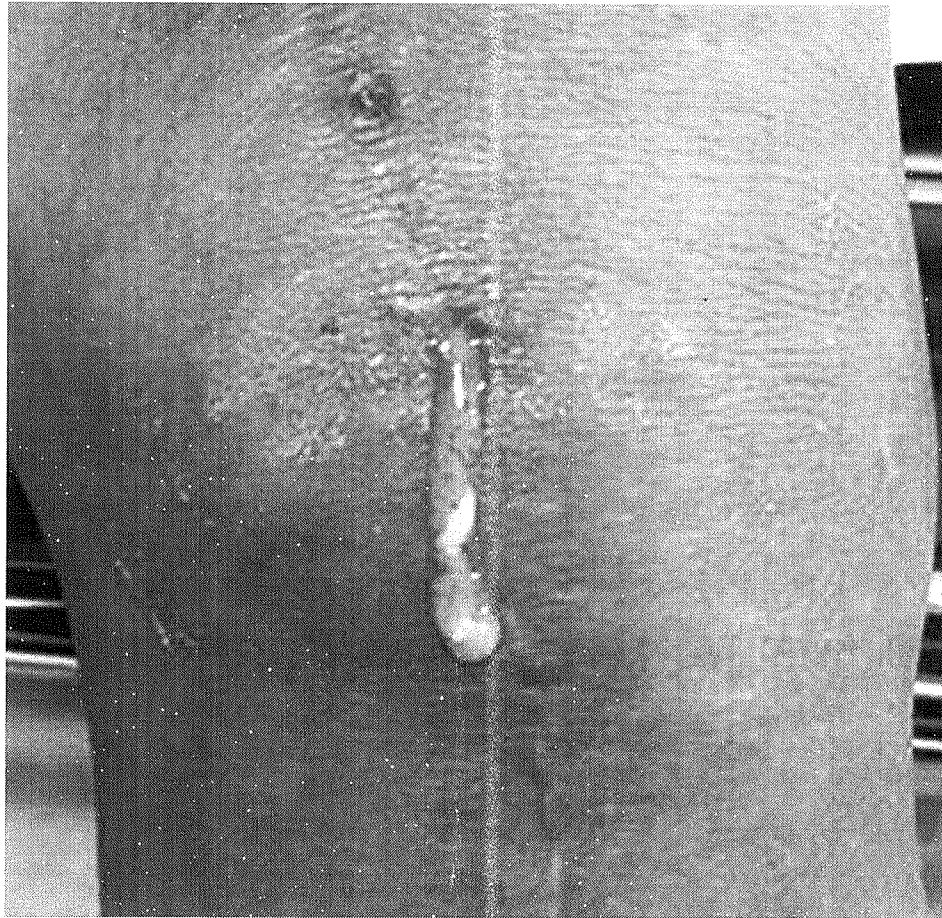

PROVA N.2
ESTRATTA

[Handwritten signature]





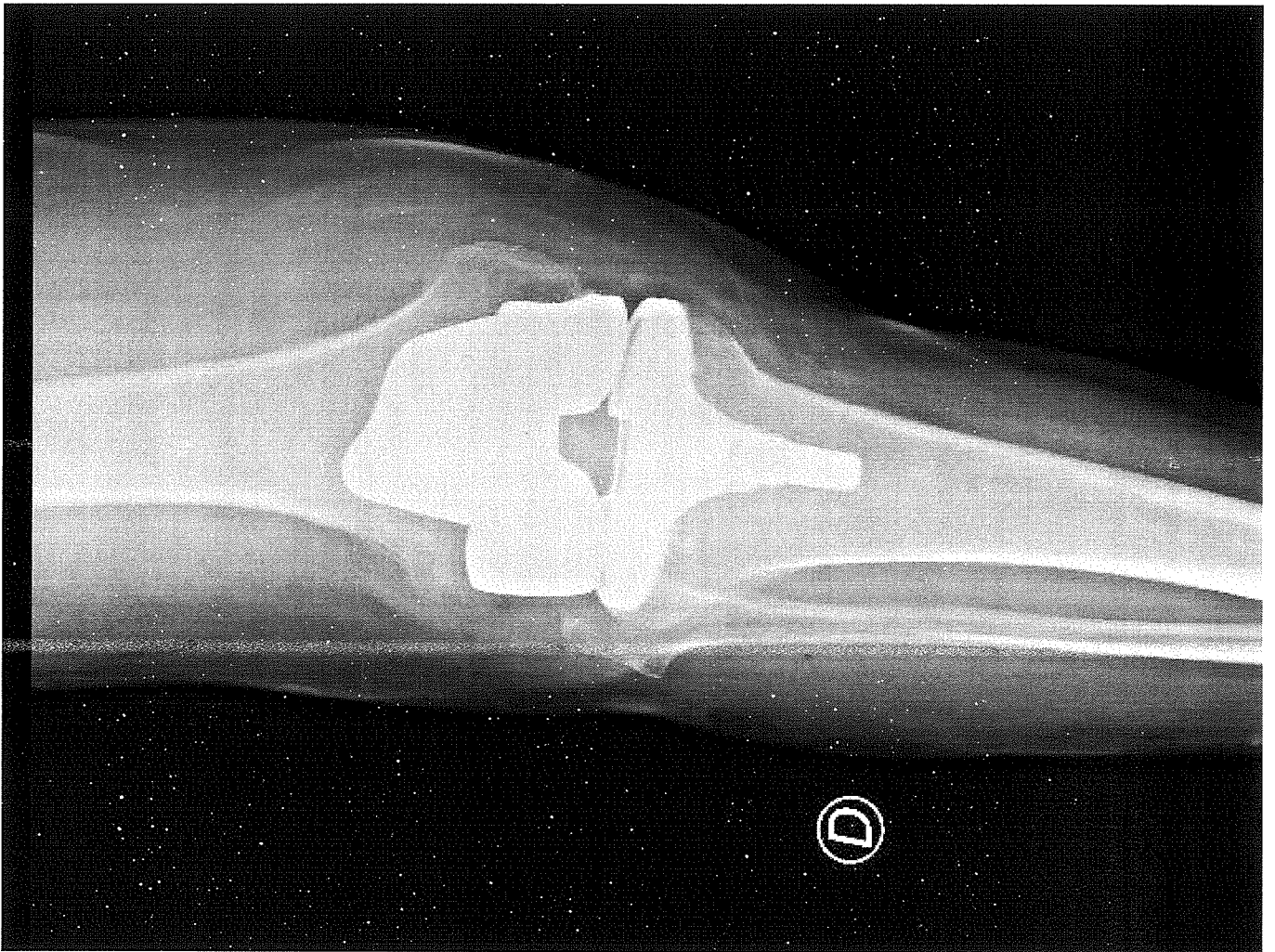

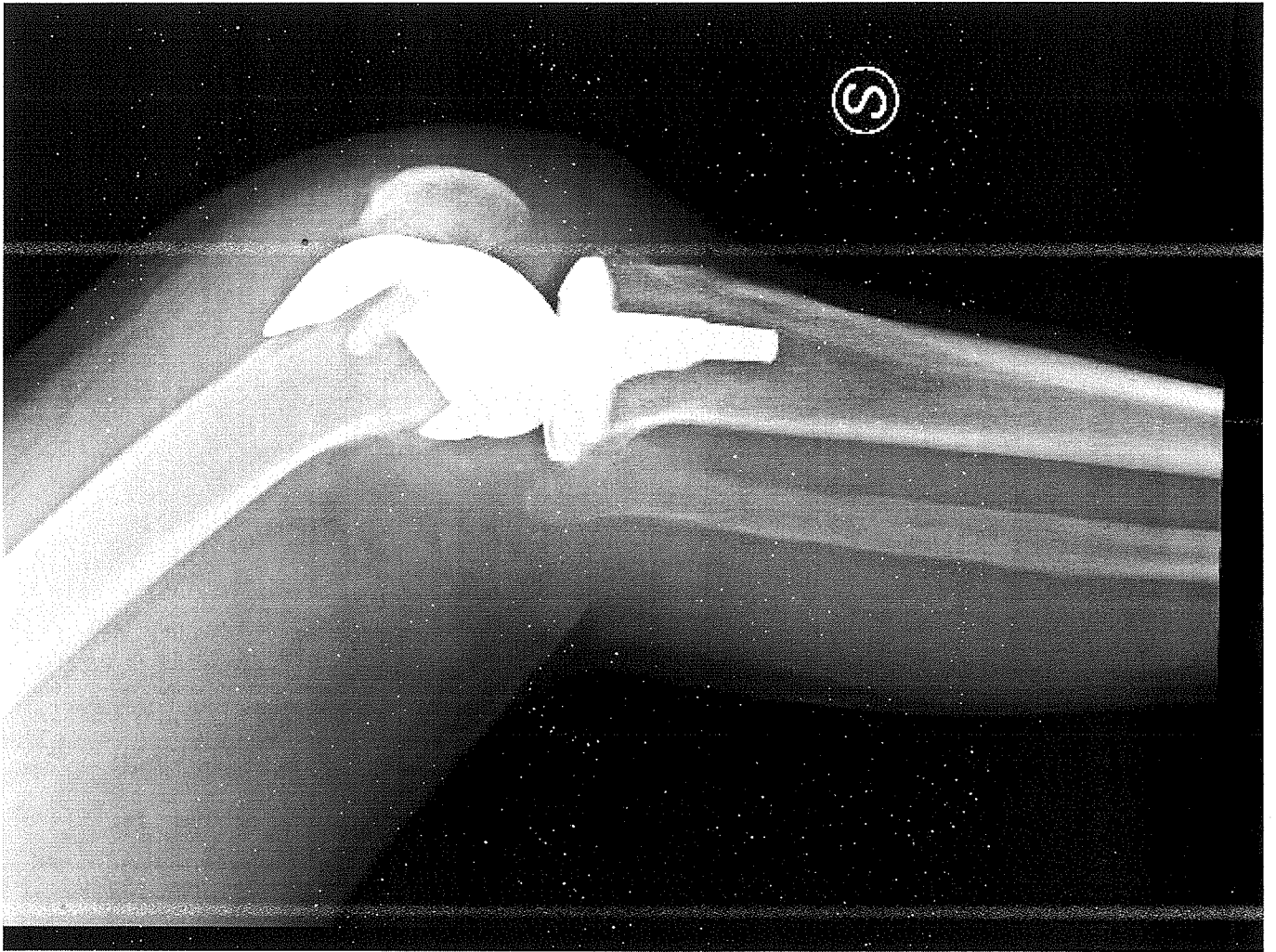

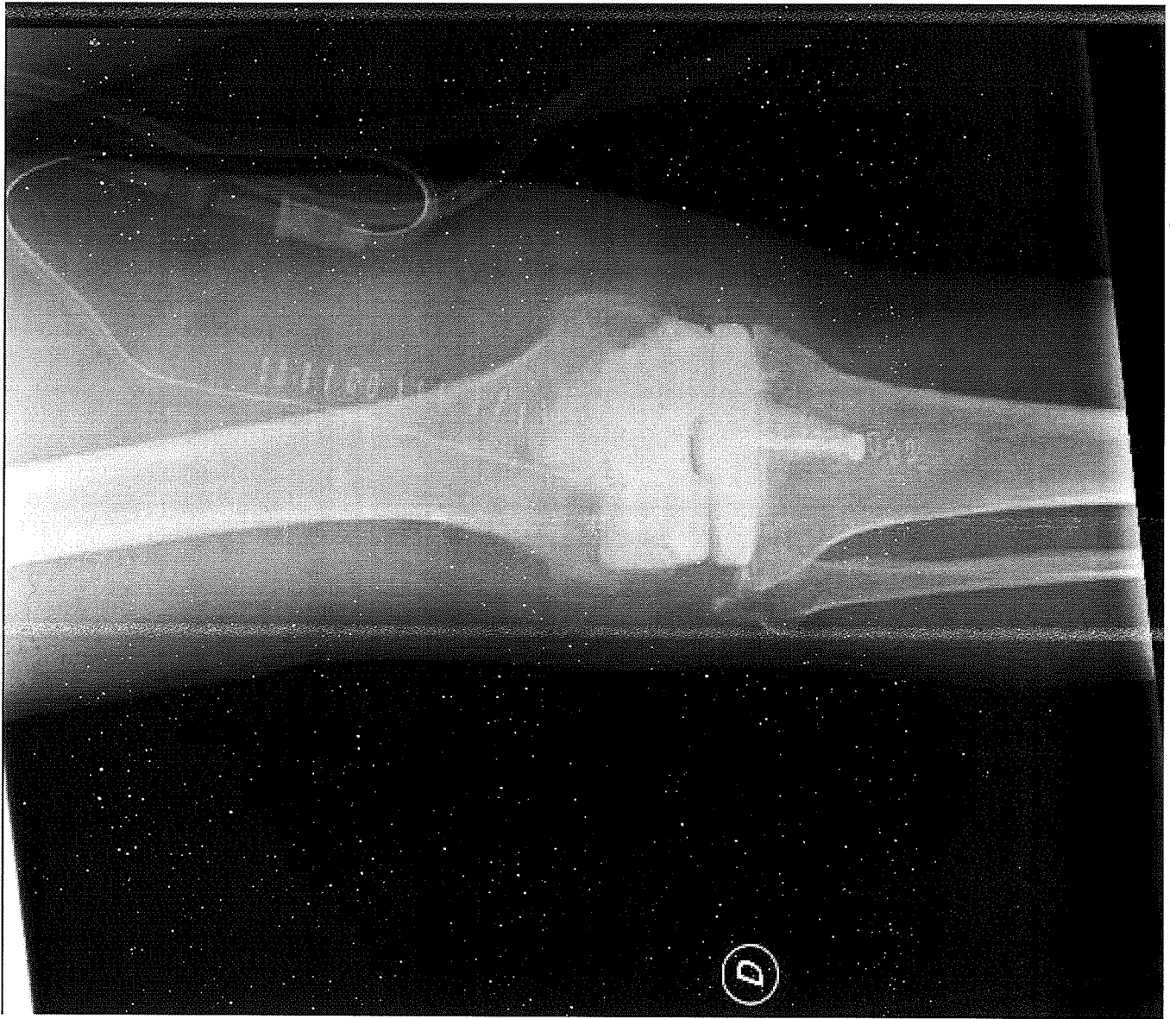

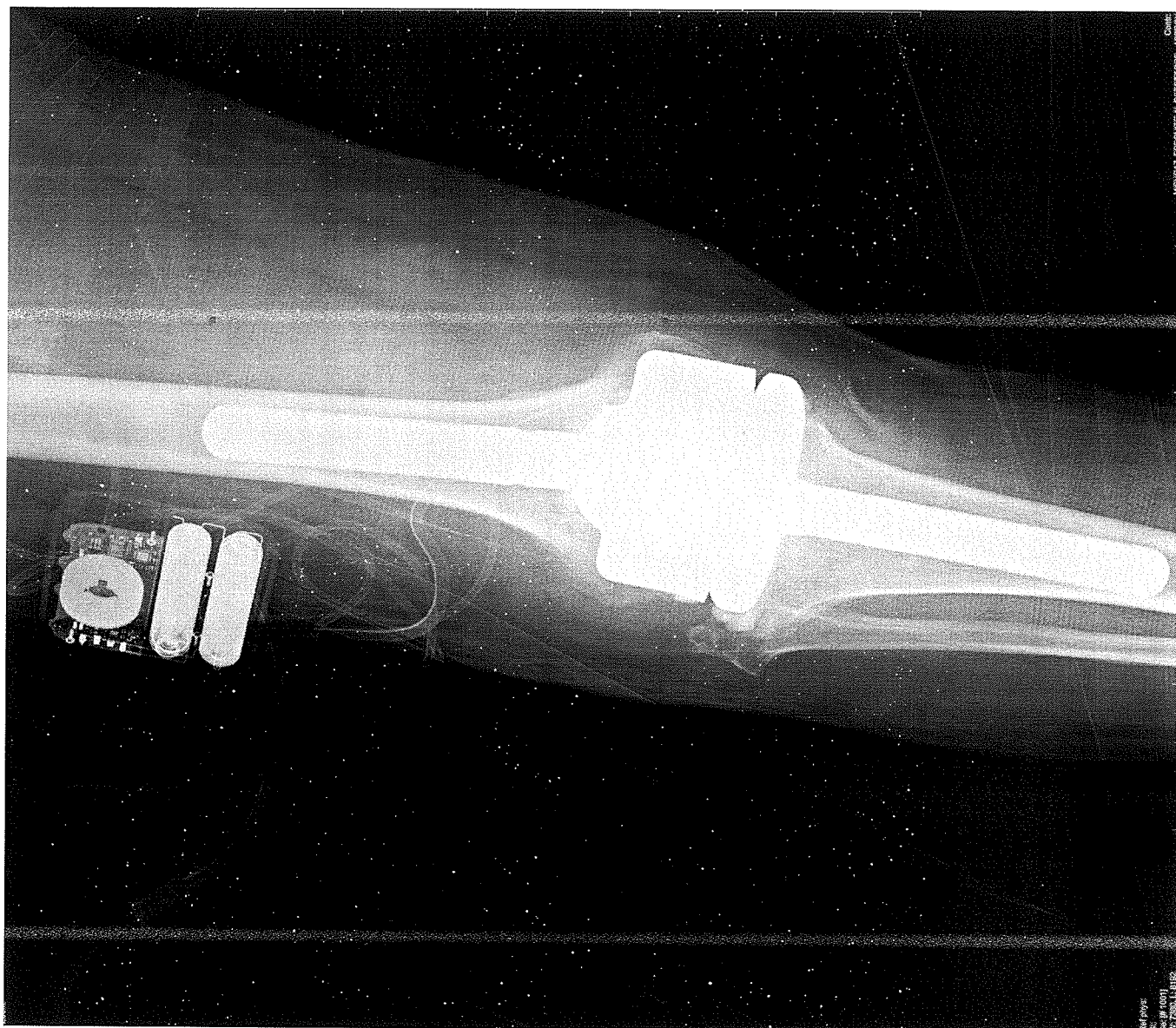

REV 1/04
S&P 1001
V7 750.1.1.102

MSBUDZ ESERCIZIO AL DETETTORE APPROX

Conte



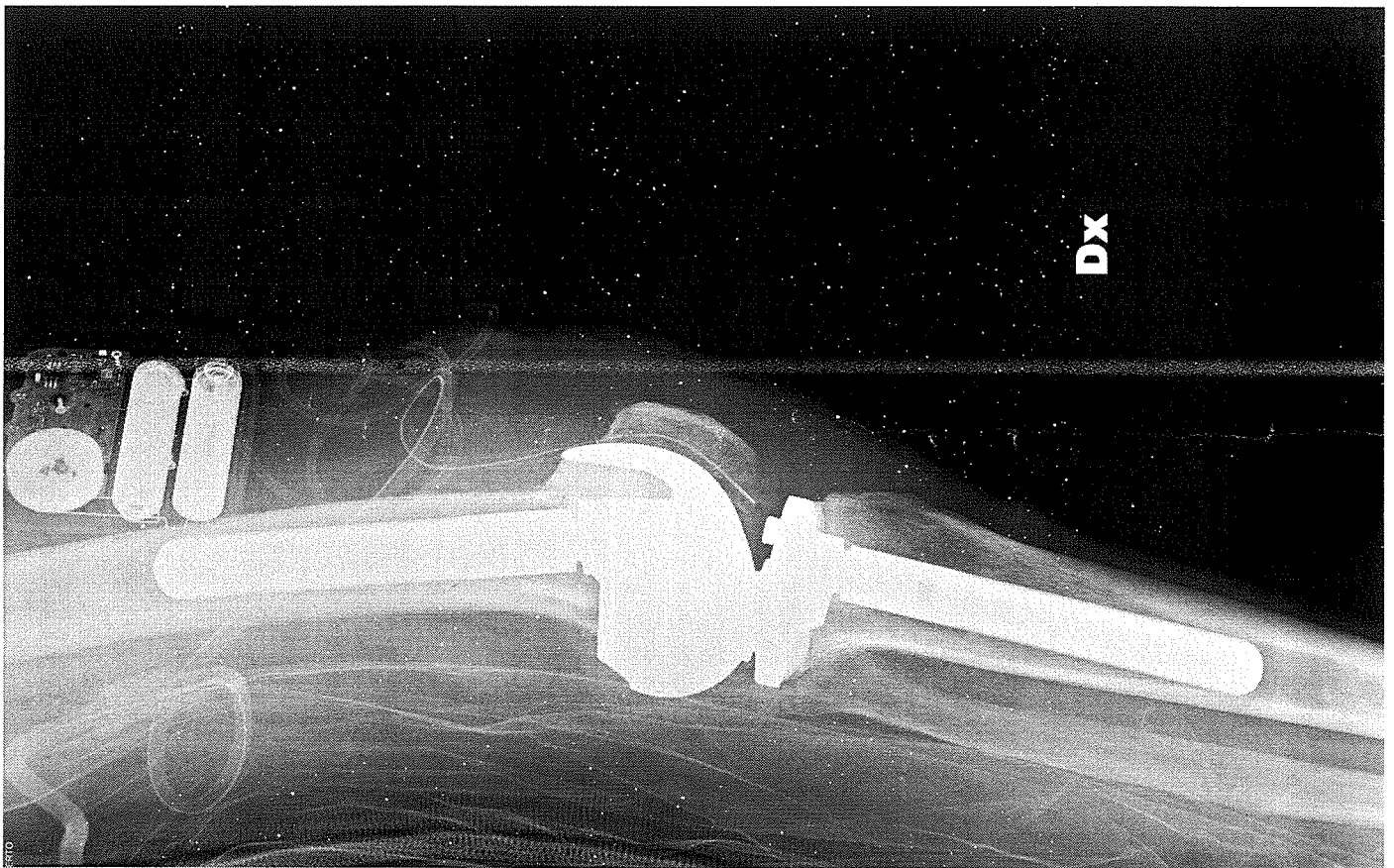

**QUANDO C'E'
L'INDICAZIONE A
COMPILARE UN P.R.I.
DOPO UNA FRATTURA
PERTROCANTERICA?**

PROVA NON
ESTRATA

A stylized handwritten signature in black ink, consisting of several overlapping loops and a long horizontal stroke.

QUANDO E' NECESSARIA L'ATTIVAZIONE DI ASSISTENZA A.D.I.?

PROVA N. 3

GESTIONE DI UNA FRATTURA DI POLSO

PROVA NON
ESATTA

A stylized handwritten signature, possibly reading 'T. B. R.', located at the bottom right of the page.