CASO 3:

Donna, 66 anni.

Pensionata, autonoma, vive con il marito e un figlio.
Accesso in ambulatorio con urgenza.
Riferisce caduta in vacanza 5 giorni fa con trauma spalla destra, triage e first care in altro centro.
Arto superiore edematoso, dolente e con ROM attivo inefficace.

Indossa già tutore di immobilizzazione.
Non deficit VNP attivi.

Storia clinica: 2 parti cesarei, ipertensione arteriosa e sindrome ansioso-depressiva.

Prova non estratta

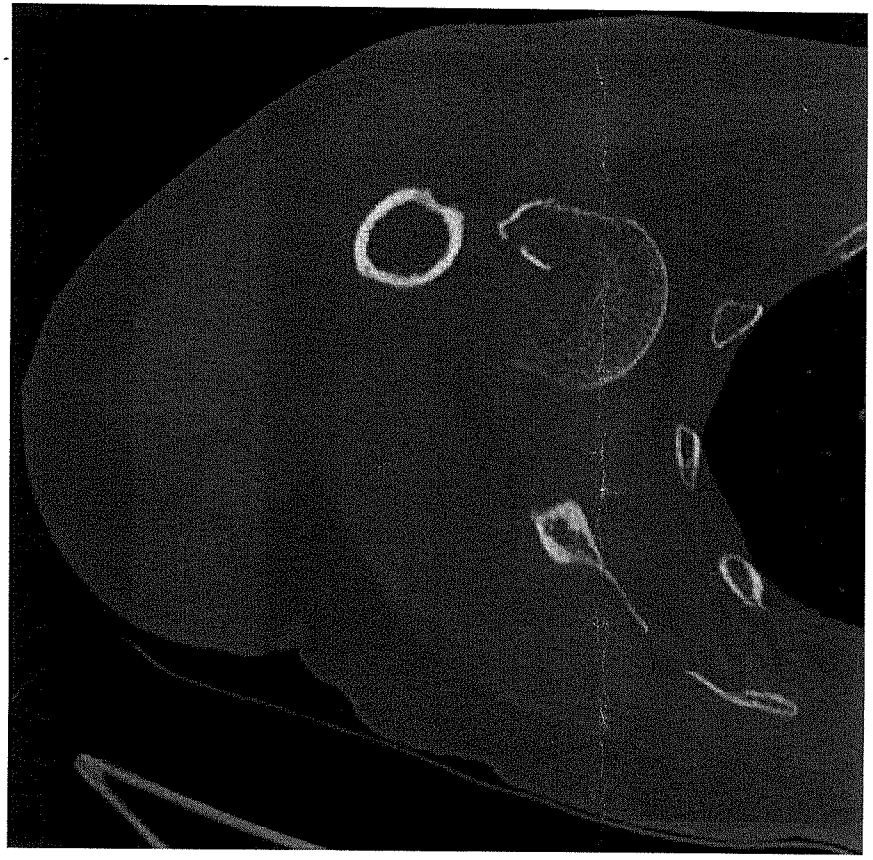

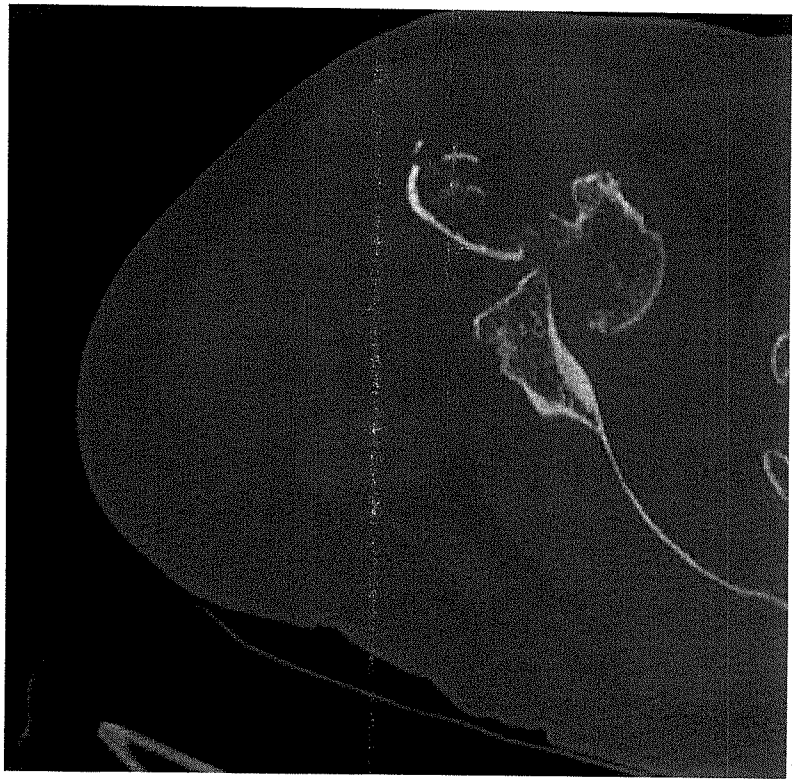

2

ASSIALE

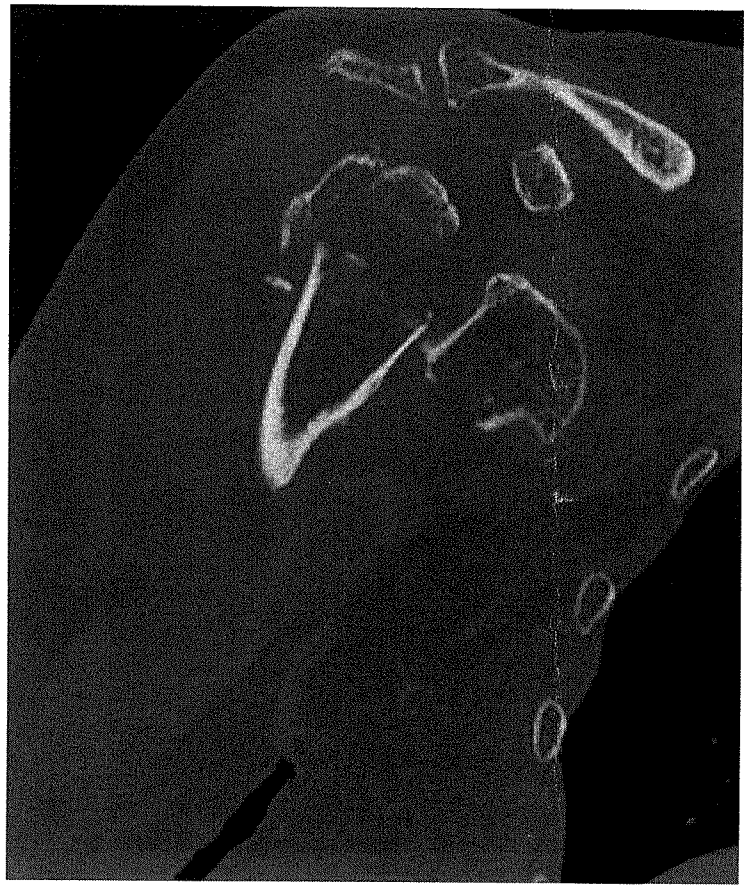

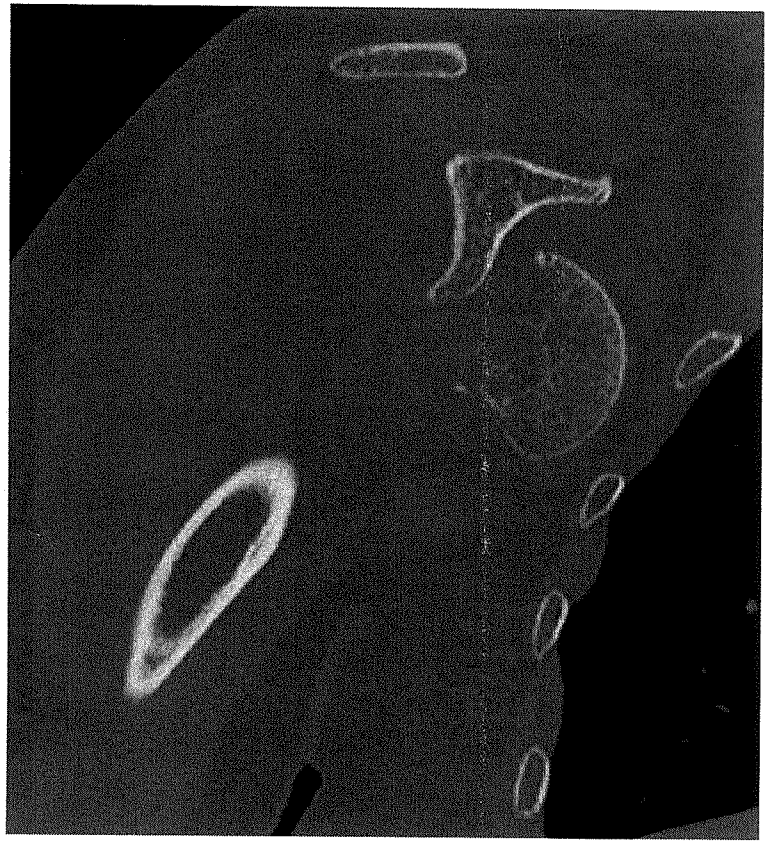

3

CORONALE

9
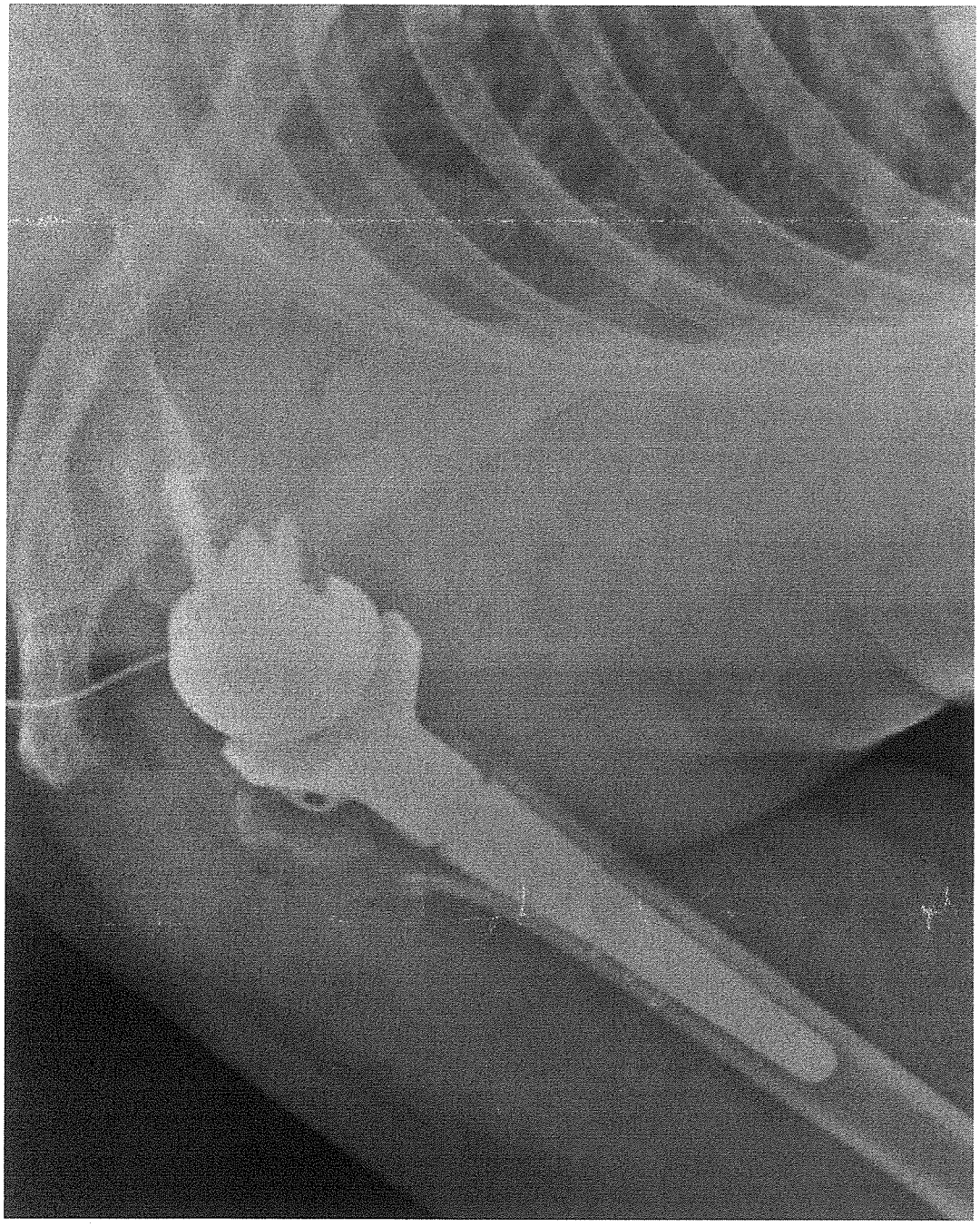
SAGITTALE